

Case report

Open Access

## Visceral leishmaniasis with cardiac involvement in a dog: a case report

Mónica López-Peña\*<sup>1</sup>, Nuria Alemañ<sup>2</sup>, Fernando Muñoz<sup>1</sup>,  
Dolors Fondevila<sup>3</sup>, María Luisa Suárez<sup>1</sup>, Ana Goicoa<sup>1</sup> and Jose María Nieto<sup>1</sup>

Address: <sup>1</sup>Hospital Clínico Veterinario Rof Codina, Dpto. Ciencias Clínicas Veterinarias, Universidade de Santiago de Compostela, Spain, <sup>2</sup>Dpto. de Anatomía y Producción Animal, Facultade de Veterinaria de Lugo, Universidade de Santiago de Compostela, Spain and <sup>3</sup>Dpt. Medicina i Cirurgia Animals, Facultat de Veterinària, Universitat Autònoma de Barcelona, Spain

Email: Mónica López-Peña\* - monica.lopez@usc.es; Nuria Alemañ - nuria.alemany@usc.es; Fernando Muñoz - fernandom.munoz@usc.es; Dolors Fondevila - Dolors.Fondevila@uab.cat; María Luisa Suárez - maruska.suarez@usc.es; Ana Goicoa - ana.goicoa@usc.es; Jose María Nieto - vaumicel@hotmail.com

\* Corresponding author

Published: 30 April 2009

Received: 30 October 2008

Acta Veterinaria Scandinavica 2009, 51:20 doi:10.1186/1751-0147-51-20

Accepted: 30 April 2009

This article is available from: <http://www.actavetscand.com/content/51/1/20>

© 2009 López-Peña et al; licensee BioMed Central Ltd.

This is an Open Access article distributed under the terms of the Creative Commons Attribution License (<http://creativecommons.org/licenses/by/2.0>), which permits unrestricted use, distribution, and reproduction in any medium, provided the original work is properly cited.

### Abstract

A dog presented with cutaneous nodules, enlarged lymph nodes and oedema in limbs, face and abdomen. The diagnosis of visceral leishmaniasis was established by identification of *Leishmania* amastigotes within macrophages from skin and popliteal lymph node biopsies. At necropsy, lesions were found in different organs, but it was particularly striking to observe large areas of pallor in the myocardium. Histological examination revealed an intense chronic inflammatory reaction in many organs, and numerous macrophages were found to contain amastigote forms of *Leishmania*. The inflammatory reaction was especially severe in the heart, where large areas of the myocardium appeared infiltrated with huge numbers of mononuclear immune cells, causing cardiac muscle atrophy and degeneration. Despite the severe inflammation, the number of parasitized macrophages was low in the myocardium, as revealed by immunohistochemical staining of *Leishmania* amastigotes. Because cardiac involvement is not usually described in this condition, this dog represents a very rare case of canine visceral leishmaniasis with affection of the myocardium.

### Background

Canine leishmaniasis is a zoonotic parasitic disease caused by an intracellular protozoan of the genus *Leishmania* that is transmitted to the dog by the bite of blood-sucking sand flies (*Phlebotomus* species). The parasite reproduces itself within the host's macrophages and, as a consequence, causes an intense mononuclear inflammatory reaction consisting of mononuclear immune cells. In the Mediterranean countries, *L. infantum* is the species usually implicated in canine visceral leishmaniasis, a severe systemic form of the disease characterized by pro-

gressive wasting due to the involvement of multiple organs such as spleen, liver, lymph nodes, bone marrow, kidneys and skin [1,2]. The clinical presentation of canine visceral leishmaniasis vary widely depending both on the organ(s) affected and the extent of functional impairment caused by the infection, and therefore, diagnosis may become a real challenge, particularly if the animal do not live in an endemic area or, alternatively, if the disease appears in an unusual clinical form [3]. In this report we describe an atypical form of canine visceral leishmaniasis with severe affection of the myocardium.

### Case presentation

An 11-year-old female Basset Hound was presented to the Hospital Clínico Veterinario Rof Codina with a history of swelling of the head and limbs. On initial evaluation, abnormal physical examination findings included non-ulcerated cutaneous nodules, a generalized mild lymphadenomegaly of the superficial lymph nodes, a stiff gait and oedema in limbs, face and abdomen. Haematological abnormalities included normochromic anaemia (haematocrit value of 32.9 per cent), lymphopenia/monocytopenia ( $0.6 \times 10^9/l$ ), thrombocytopenia ( $54 \times 10^9/l$ ) and hypoalbuminemia (2.10 g/dl). Blood urea nitrogen (BUN) and creatinine values were under normal ranges, but urine specific gravity was 1.025, with protein level of 2+. An electrocardiogram (ECG) showed low amplitude of the QRS complex with normal cardiac rate and rhythm. Routine histological evaluation of biopsies obtained from the skin and the popliteal lymph node revealed a chronic non-suppurative inflammation consisting mainly of macrophages and some plasma cells and lymphocytes. Small vacuoles containing basophilic bodies morphologically consistent with *Leishmania* amastigotes were also seen in the cytoplasm of a few macrophages and therefore, visceral leishmaniasis was diagnosed.

A specific treatment was proposed for the dog by the practitioner, but refused by the owner. At the owner's request, the dog was euthanized two days later.

At post-mortem examination, the main abnormal external findings were multiple cutaneous nodules and generalized enlargement of the superficial lymph nodes as already noticed clinically. Abdominal lesions included splenomegaly and fibrotic, cortical striation and the presence of small whitish nodular foci in the renal cortex. The lungs were mottled tan. Multifocal areas of pallor affected the left ventricular and septal myocardium.

Samples of all organs were fixed in 10% neutral buffered formalin and embedded in paraffin according to standard laboratory procedures. Paraffin sections, 5  $\mu$ m-thick, were stained with hematoxylin and eosin (H-E) and Giemsa stains, and evaluated by light microscopic examination. The presence of *Leishmania* amastigotes in tissues was investigated by indirect immunoperoxidase staining by using a rabbit polyclonal anti-*Leishmania* antibody [4].

The most important histopathological finding was the presence of an intense chronic inflammatory reaction composed of mononuclear cells (predominantly monomorphic macrophages, but also plasma cells and lymphocytes) in most organs. In the heart, the myocardium showed a dense accumulation of macrophages between the muscle fibers (Fig 1) and also areas of cardiac muscle atrophy, degeneration and loss of myocardiocytes (Fig 2).



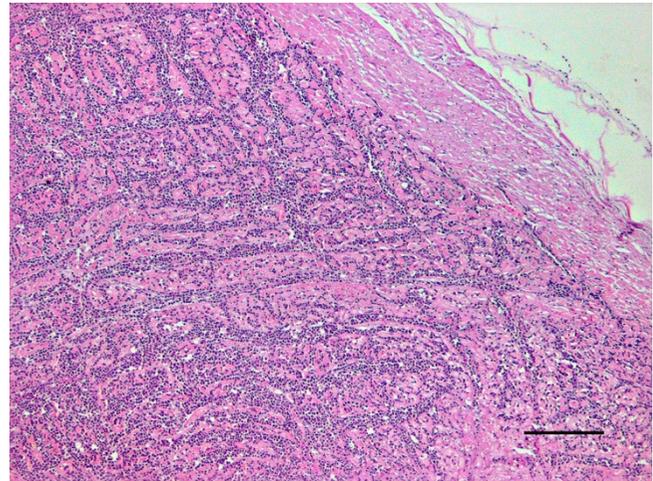

**Figure 1**  
**Granulomatous myocarditis.** Severe interstitial infiltration of macrophages and some lymphocytes and plasma cells in the myocardium. HE. Bar = 200  $\mu$ m.

The lungs showed small foci of interstitial thickening associated with bronchioles and small vessels; these foci displayed mononuclear infiltration, which were also observed in the pleura. In the liver, small aggregates of large macrophages were found throughout the parenchyma and, in the kidneys, we found evidence of membranoproliferative glomerulonephritis, as well as of interstitial infiltration of inflammatory mononuclear cells. The spleen exhibited a marked lymphocyte depletion affecting mainly the periarterial lymphatic sheaths; in



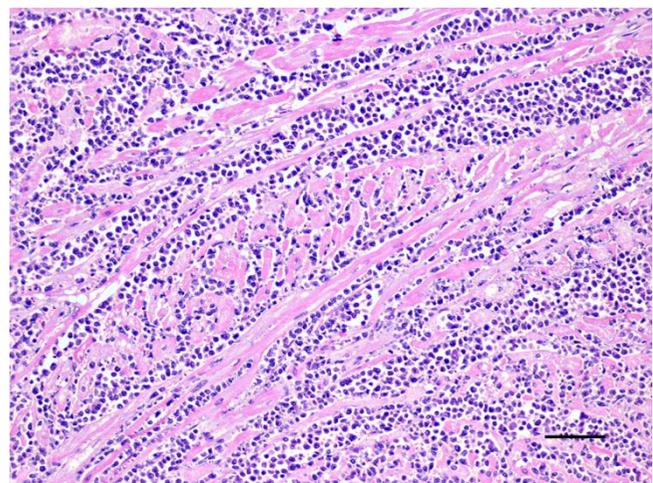

**Figure 2**  
**Granulomatous myocarditis.** Non-suppurative myocarditis with cardiac muscle atrophy, degeneration and loss of myocardiocytes. HE. Bar = 200  $\mu$ m.

agreement with the clinical finding of anaemia, large numbers of single megakaryocytes were observed in the red pulp.

The parasite load was high in spleen, lymph nodes and liver, organs where most of the macrophages had large cytoplasmic parasitophorous vacuoles with round basophilic nucleus and distinct bar-shaped paranuclear kinetoplast, morphological features compatible with *Leishmania* amastigotes. In lungs, kidneys and skin, amastigote forms of *Leishmania* were seen inside macrophages, but with restricted distribution in the inflammatory infiltrate. Notably, the parasite load was extremely low in the heart, since only a few macrophages were parasitized, requiring careful search to identify them in a background of severe inflammation.

The identification of parasitized macrophages was greatly facilitated in all organs, but especially in the heart, by the immunohistochemical detection of *Leishmania* antigens, resulting in a strong labelling of amastigotes inside macrophages (Fig 3).

### Conclusion

Cardiac involvement in canine visceral leishmaniasis appears to be anecdotal, since only a very few cases of cardiomyopathy during the course of the disease have been reported in the literature to date [5-7]. However, only in a recent study, to the authors' knowledge, a direct relationship between the presence of lesions in the myo-

cardium and *Leishmania* amastigotes has been undoubtedly demonstrated [8].

In the case we report here, the occurrence of subcutaneous oedemas was attributed to hypoalbuminemia as a result of nephropathy with protein loss, with changes in the ECG that correlated with this initial diagnosis. After the definitive diagnosis of visceral leishmaniasis, renal dysfunction can be explained by glomerulonephritis due to deposition of immune complexes, while changes in ECG may be also explained by the occurrence of myocarditis caused by *Leishmania*. Therefore, affection of the myocardium and, as a consequence, impairment of the cardiac function must be added to the plethora of lesions and clinical signs that may be present in dogs with the visceral form of this chronic parasitic disease.

### Competing interests

The authors declare that they have no competing interests.

### Authors' contributions

MLP and JMN were responsible for the necropsy and the histological examination. NA and DF were responsible for the immunohistochemistry. FM, AG and MLS were responsible for the clinical examination of the dog. All authors were involved in drafting the manuscript and gave final approval of the manuscript.

### Acknowledgements

The authors gratefully acknowledge Ms. Meli Carreira for excellent technical assistance.

### References

1. Alvar J, Cañavate C, Molina R, Moreno J, Nieto J: **Canine leishmaniasis**. *Adv Parasitol* 2004, **57**:1-88.
2. Baneth G, Koutinas AF, Solano-Gallego L, Bourdeau P, Ferrer L: **Canine leishmaniasis – new concepts and insights on an expanding zoonosis: part one**. *Trends Parasitol* 2008, **24**:324-330.
3. Blavier A, Keroack S, Denerolle PH, Goy-Thollot I, Chabanne L, Cadore JL, Bourdoiseau G: **Atypical forms of canine leishmaniasis**. *Vet J* 2001, **162**:108-120.
4. Ferrer L, Rabanal R, Domingo M, Ramos JA, Fondevila D: **Identification of *Leishmania donovani* amastigotes in canine tissues by immunoperoxidase staining**. *Res Vet Sci* 1988, **44**:194-196.
5. Ajello P, Catarsini O: **A case of leishmaniasis in a dog with muscular and cardiac symptoms**. *Atti della Societa Italiana delle Scienze Veterinarie* 1976, **30**:368-74.
6. Taccini E: **Anatomo-histopathological findings in cardiomyopathy following canine leishmaniasis**. *Atti della Societa Italiana delle Scienze Veterinarie* 1980, **34**:271.
7. Büngener W, Mehlitz D: **Atypisch verlaufende *Leishmania donovani* infektion bei hunden**. *Histopathologische befunde*. *Tropenmed Parasitol* 1977, **28**:175-180.
8. Torrent E, Leiva M, Segalés J, Franch J, Peña T, Cabrera B, Pastor J: **Myocarditis and generalised vasculitis associated with leishmaniasis in a dog**. *J Small Anim Pract* 2005, **46**:549-552.



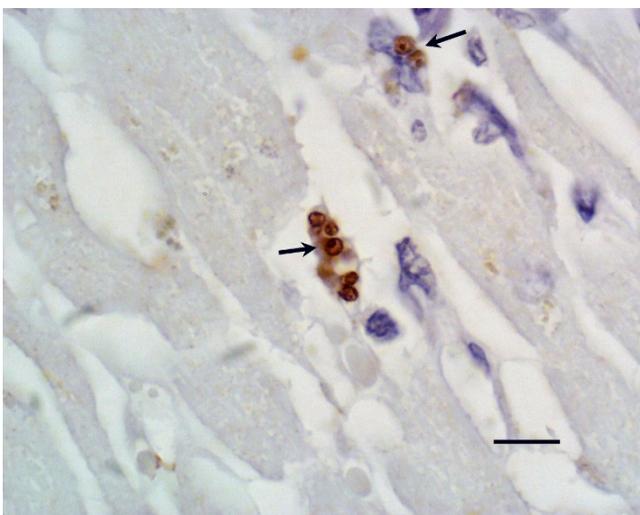

**Figure 3**  
**Leishmania in myocardium.** Amastigotes of *Leishmania* (arrows) inside macrophages located between muscular fibers of the myocardium. Anti-*Leishmania* antibody, indirect immunoperoxidase staining, mild hematoxylin counterstain. Bar = 6  $\mu$ m.