# **CASE REPORT**

# Feasibility of Intraoperative Fusion Imaging Using Non-Contrast CT Scan for EVAR in Ruptured Abdominal Aortic Aneurysm

## Marc Masana Llimona, Pere Altés Mas<sup>\*</sup>, Lucía Martínez Carnovale, Secundino Llagostera Pujol

Department of Angiology and Vascular Surgery, Hospital Universitari Germans Trias i Pujol, Universitat Autònoma de Barcelona, Spain

## WHAT THIS PAPER ADDS

Fusion imaging often requires contrast computed tomography (CT) as guidance for aortic endovascular treatment. Endovascular aneurysm repair (EVAR) was successfully achieved under image fusion guidance using noncontrast CT with VesselNavigator® in a patient with ruptured abdominal aneurysm and simultaneous acute renal failure.

**Introduction:** Acute renal failure is a frequent major complication (24%) of endovascular repair for ruptured abdominal aneurysm (rAAA). Iodinated contrast media is known to be nephrotoxic. This report describes a case of endovascular aneurysm repair (EVAR) under fusion imaging guidance in a patient diagnosed with a rAAA after non-contrast CT. Written consent was obtained from the patient.

**Report:** A 73 year old patient with stage IV chronic kidney failure and contrast-induced nephropathy was diagnosed with rAAA using non-contrast CT. Subsequently, the patient was treated with EVAR using fusion imaging.

**Discussion:** EVAR with fusion imaging after non-contrast CT was safe in a patient with rAAA. It could represent an option for patients with acute renal failure in emergency settings.

© 2020 The Author(s). Published by Elsevier Ltd on behalf of European Society for Vascular Surgery. This is an open access article under the CC BY-NC-ND license (http://creativecommons.org/licenses/by-nc-nd/4.0/).

Article history: Received 22 November 2019, Revised 3 March 2020, Accepted 9 March 2020,

Keywords: Acute renal failure, Contrast induced nephropathy, Endovascular aortic repair, Fusion imaging, Ruptured abdominal aortic aneurysm

## INTRODUCTION

Acute renal failure is a common major complication (24%) of endovascular repair for ruptured abdominal aneurysm (rAAA).<sup>1</sup> Nephrotoxicity of iodinated contrast media remains a limitation for endovascular procedures. Fusion imaging has already been used in elective endovascular aneurysm repair (EVAR) in patients with non-contrast CT-scan AAA diagnosis.<sup>2</sup> This report describes an EVAR with fusion imaging in a patient diagnosed with rAAA after non-contrast CT.

#### **CASE REPORT**

A 73 year old man presented to the emergency room with diarrhoea and syncope while standing. His past medical

2666-688X/© 2020 The Author(s). Published by Elsevier Ltd on behalf of European Society for Vascular Surgery. This is an open access article under the CC BY-NC-ND license (http://creativecommons.org/licenses/by-nc-nd/4.0/). https://doi.org/10.1016/j.ejvsvf.2020.03.001

history included a mild dementia, high blood pressure, dyslipidaemia, and stage IV chronic kidney failure. The first blood test in the emergency room showed haemoglobin of 12.6 g/dL, creatinine of 1.95 mg/dL, and d-dimer of 18473 ng/mL. The patient was haemodynamically stable.

He was admitted in the internal medicine ward and a thoracic contrast CT scan was performed to rule out pulmonary thromboembolism, because this was the first diagnostic consideration. CT revealed a left ventricular hypertrophy and an aortic arch of 47-mm diameter; nevertheless, there were no signs of pulmonary embolism. Two days later the patient's overall condition worsened; a painful abdominal palpation was noted, he suffered a contrast-induced nephropathy, and acute anaemia was detected in blood tests (creatinine of 2.45 mg/dL and haemoglobin of 9.1 g/dL). An abdominal non-contrast CT scan was performed. Given the renal failure, contrast media was avoided. A rAAA with an extensive retroperitoneal collection was found (Fig. 1).

The patient was taken immediately to the operating room. The non-contrast CT scan was analysed using Horos<sup>TM</sup> (Horos software ver. 2.0.2, Horos Project, Annapolis, MD,

<sup>\*</sup> Corresponding author. Department of Angiology and Vascular Surgery, Hospital Universitari Germans Trias i Pujol, Badalona, Universitat Autònoma de Barcelona, Spain.

E-mail address: paltesmas@gmail.com (Pere Altés Mas).

Fig. 1. Non-contrast CT scan showing a ruptured abdominal aortic aneurysm and a right retroperitoneal haematoma.

USA), an open source medical viewer, for aortic measurements and endograft preselection. Then, fusion imaging was prepared using VesselNavigator of Azurion (Philips, Amsterdam, Netherlands). Segmentation of the infrarenal aorta (the process of selection of the pixels corresponding to the region of interest) in this case, because of a lack of contrast media, had to be corrected manually (Fig. 2).<sup>3</sup>

The endograft implantation was performed in a hybrid operating room. Live fluoroscopic images were matched with previous aortic segmentation images. After locating renal arteries with 10 mL of contrast media. a 36 mm Endurant IIs (Medtronic, Santa Rosa, CA, USA) was implanted. The bifurcated graft was completed with a 16 imes16  $\times$  124 mm limb for the left common iliac artery, and 16  $\times$  13  $\times$  124 mm and 16  $\times$  13  $\times$  93 mm limbs for the right external iliac artery. Manual injections of 5 mL of contrast media were employed to locate internal iliac arteries. A left internal iliac occlusion and a right common iliac aneurysm were found. Nester coils (Cook Medical, Bloomington, IN, USA) were deployed in the aortic aneurysm sac and right iliac aneurysm through a parallel catheter. This procedure required 7 mL of contrast media. Remodelling of the endograft was done using a Reliant balloon (Medtronic). Postprocedural control was verified using 15 mL of contrast media: no endoleaks were found and both renal arteries remained patent. A residual dissection was fixed in the left external iliac artery with an Astron Pulsar 8 imes 60 mm stent (Biotronik, Berlin, Germany). A total amount of 47 mL of contrast media was used for the whole procedure. The patient remained in the hospital for two weeks because of social concerns; finally he was discharged with a creatinine of 2.05 mg/dL and a haemoglobin of 8.9 g/dL.

One month later, the patient had already recovered his basal renal function (creatinine of 1.85 mg/dL) and from the anaemia (haemoglobin of 11.4 g/dL). Under nephroprotection, a surveillance contrast CT revealed complete aneurysm exclusion with partial resolution of the retroperitoneal collection (Fig. 3).

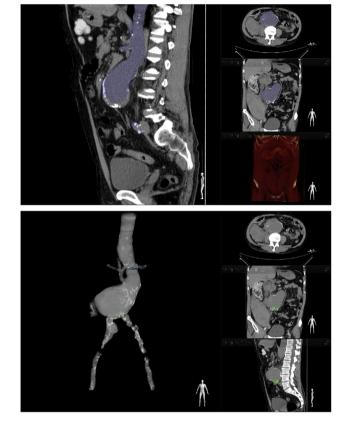

Fig. 2. Manually achieved fusion images using VesselNavigator of Azurion platform (Philips®).

## DISCUSSION

An aortic abdominal aneurysm rupture is a life-threatening surgical emergency. A quick process from diagnosis to treatment is essential; nevertheless, an atypical presentation may result in diagnostic delay.<sup>4</sup> Currently, EVAR is the first-line treatment for these patients, when feasible.<sup>5</sup>

High-resolution contrast CT scan provides a reliable diagnosis as well as providing anatomical requirements for EVAR (neck length and diameter, suprarenal and infrarenal angulations, distal fixation site length and diameter, and circumferential calcification and thrombus). Although some thrombus could appear to have higher density than blood (especially in patients with anaemia), a non-contrast CT is limited in this regard.

It is not uncommon to deal with rAAA diagnosed using non-contrast CT in an emergency setting. In the present case, internists were reluctant to use iodinated contrast because the patient suffered from contrast-induced nephropathy. It was decided to use fusion imaging to reduce the iodinated contrast dose during the procedure. Noncontrast CT was used for this purpose in an attempt to avoid another time-consuming contrast CT in a patient with a rAAA and a renal failure.<sup>6–9</sup>

The use of  $CO_2$  instead of iodinated contrast agents for arterial and venous angiography has been reported in many studies.<sup>10,11</sup>  $CO_2$ -EVAR is technically feasible and demonstrates a prominent protective effect on renal function.<sup>12</sup>

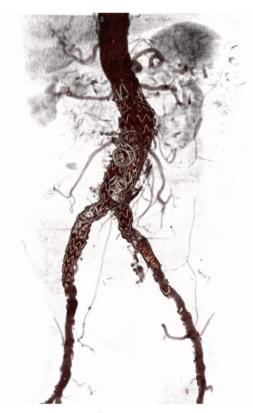

Fig. 3. Surveillance contrast CT scan.

However, it demands careful consideration of the status of the aortic lumen, which cannot be determined by CO<sub>2</sub> angiography and simple CT alone. Also, IVUS can be employed, during aneurysmal aorta procedures, not only to properly size the aortic stent graft but also to reduce the amount of medium contrast and radiation exposure.<sup>13</sup> Regrettably, these tools are not available at the study centre.

#### Conclusion

EVAR with fusion imaging after non-contrast CT was safe in a patient with a rAAA. It could be an option in the emergency setting.

# **CONFLICTS OF INTEREST**

None.

## FUNDING

None.

# REFERENCES

 Guyatt GH, Akl EA, Crowther M, Gutterman DD, Schuünemann HJ. American College of chest physicians antithrombotic therapy and prevention of thrombosis panel. Executive summary: antithrombotic therapy and prevention of thrombosis, 9th ed: American College of chest physicians evidence-based clinical practice guidelines. *Chest* 2012;**141**: 7S–47S.

- 2 Martin-Gonzalez T, Hertault A, Maurel B, Midulla M, Kilani MS, Haulon S. Image fusion performed with noncontrast computed tomography scans during endovascular aneurysm repair. *J Vasc Surg Cases* 2015;**1**:53–6.
- **3** Wan T, Shang X, Yang W, Chen J, Li D, Qin Z. Automated coronary artery tree segmentation in x-ray angiography using improved hessian based enhancement and statistical region merging. *Comput Methods Programs Biomed* 2018;**157**:179– 90.
- 4 Azhar B, Patel SR, Holt PJ, Hinchliffe RJ, Thompson MM, Karthikesalingam A. Misdiagnosis of ruptured abdominal aortic aneurysm: systematic review and meta-analysis. *J Endovasc Ther* 2014;**21**:568–75.
- 5 Ali MM, Flahive J, Schanzer A, Simons JP, Aiello FA, Doucet DR, et al. In patients stratified by preoperative risk, endovascular repair of ruptured abdominal aortic aneurysms has a lower inhospital mortality and morbidity than open repair. *J Vasc Surg* 2015;61:1399–407.
- **6** Tacher V, Lin M, Desgranges P, Deux JF, Grünhagen T, Becquemin JP, et al. Image guidance for endovascular repair of complex aortic aneurysms: comparison of two-dimensional and three-dimensional angiography and image fusion. *J Vasc Interv Radiol* 2013;**24**:1698–706.
- 7 McNally MM, Scali ST, Feezor RJ, Neal D, Huber TS, Beck AW. Three-dimensional fusion computed tomography decreases radiation exposure, procedure time, and contrast use during fenestrated endovascular aortic repair. *J Vasc Surg* 2015;**61**: 309–16.
- 8 Hertault A, Maurel B, Sobocinski J, Martin Gonzalez T, Le Roux M, Azzaoui R, et al. Impact of hybrid rooms with image fusion on radiation exposure during endovascular aortic repair. *Eur J Vasc Endovasc Surg* 2014;**48**:382–90.
- 9 Wanhainen A, Verzini F, Van Herzeele I, Allaire E, Bown M, Cohnert T, et al. Editor's choice – European Society for Vascular Surgery (ESVS) 2019 clinical practice guidelines on the management of abdominal aorto-iliac artery aneurysms. *Eur J Vasc Endovasc Surg* 2019;**57**:8–93.
- 10 Patel BN, Kapoor BS, Borghei P, Shah NA, Lockhart ME. Carbon dioxide as an intravascular imaging agent: Review. *Curr Probl Diagn Radiol* 2011;40:208e17.
- 11 Kerns SR, E Hawkins IF. Carbon dioxide digital subtraction angiography: expanding applications and technical evolution. *Am J Roentgenol* 1995;**164**:735e41.
- 12 Chao A, Major K, Kumar SR, Patel K, Trujillo I, Hood DB, et al. Carbon dioxide digital subtraction angiography-assisted endovascular aortic aneurysm repair in the azotemic patient. *J Vasc Surg* 2007;45:451e8. discussion 458e60.
- 13 Hoshina K, Kato M, Miyahara T, Mikuriya A, Ohkubo N, Miyata T. A retrospective study of intravascular ultrasound use in patients undergoing endovascular aneurysm repair: its usefulness and a description of the procedure. *Eur J Vasc Endovasc Surg* 2010;40:559–63.