Investigation of the causes of mortality and morbidity in cetaceans stranded along the Catalan coast (June 2020 – May 2021)

UAB

Universitat Autònoma de Barcelona

Marta Soriano Canada
Final degree project - June 2021



FACULTAT DE VETERINÀRIA

OBJECTIVES

The aim of this study is to identify the causes of mortality and morbidity in cetaceans stranded along the Catalan coast between June 2020 and May 2021.

MATERIALS & METHODS



Necropsies and detailed pathological investigations were performed:

- Histopathologic, microbiological, serological, and biomolecular studies.
- Imaging tests (Computed Tomography) in fresh individuals.
- Rutinary tests against Cetacean Morbillivirus (CeMV) and *Brucella* spp.

RESULTS

A total of 23 cetaceans from 5 different species were necropsied: *Stenella coeruleoalba* (n=19), *Tursiops truncatus* (n=1), *Delphinus delphis* (n=1), *Globicephala melas* (n=1), and *Grampus griseus* (n=1).



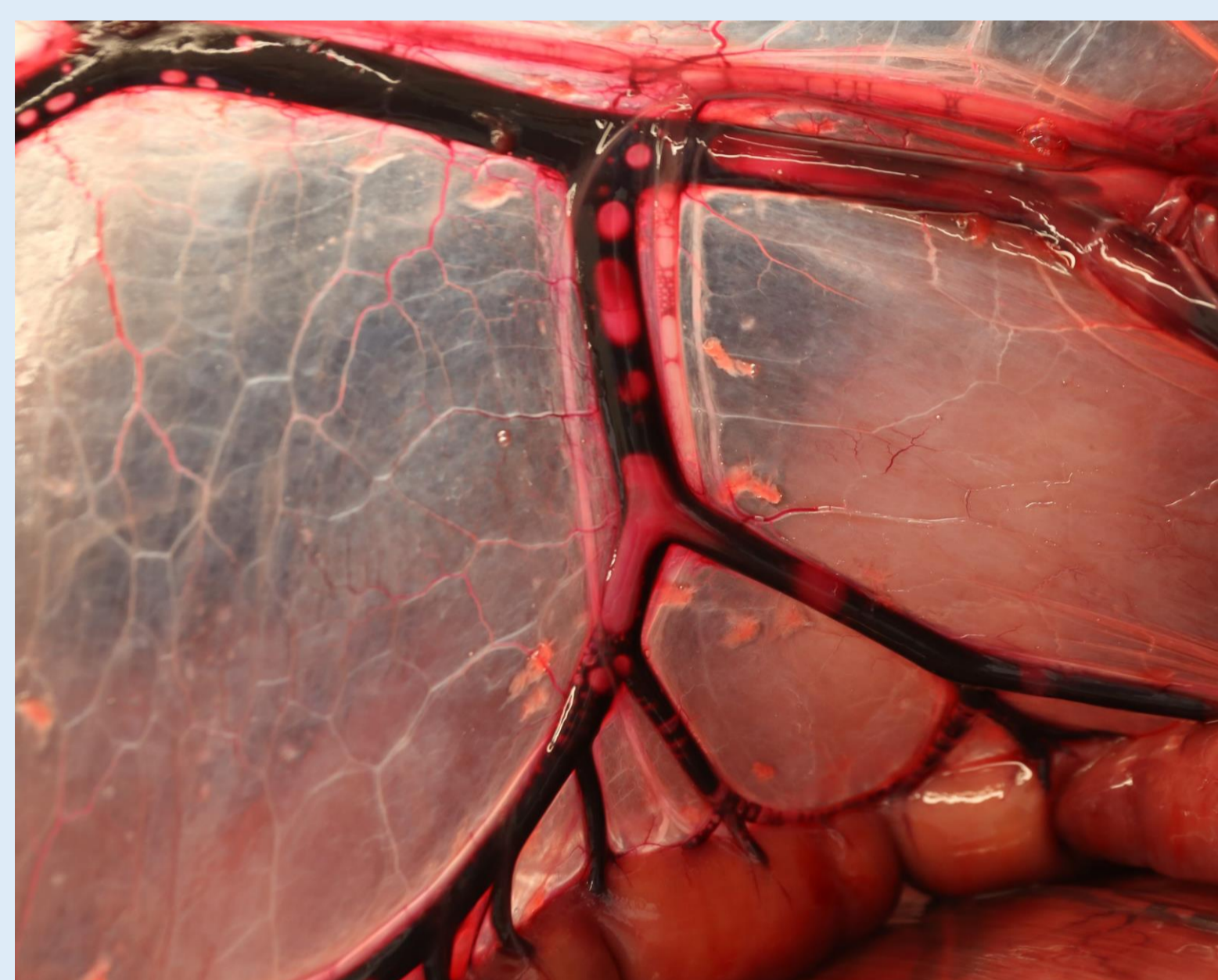

Figure 1. Presence of gas bubbles in the mesenteric veins (N-124/21)

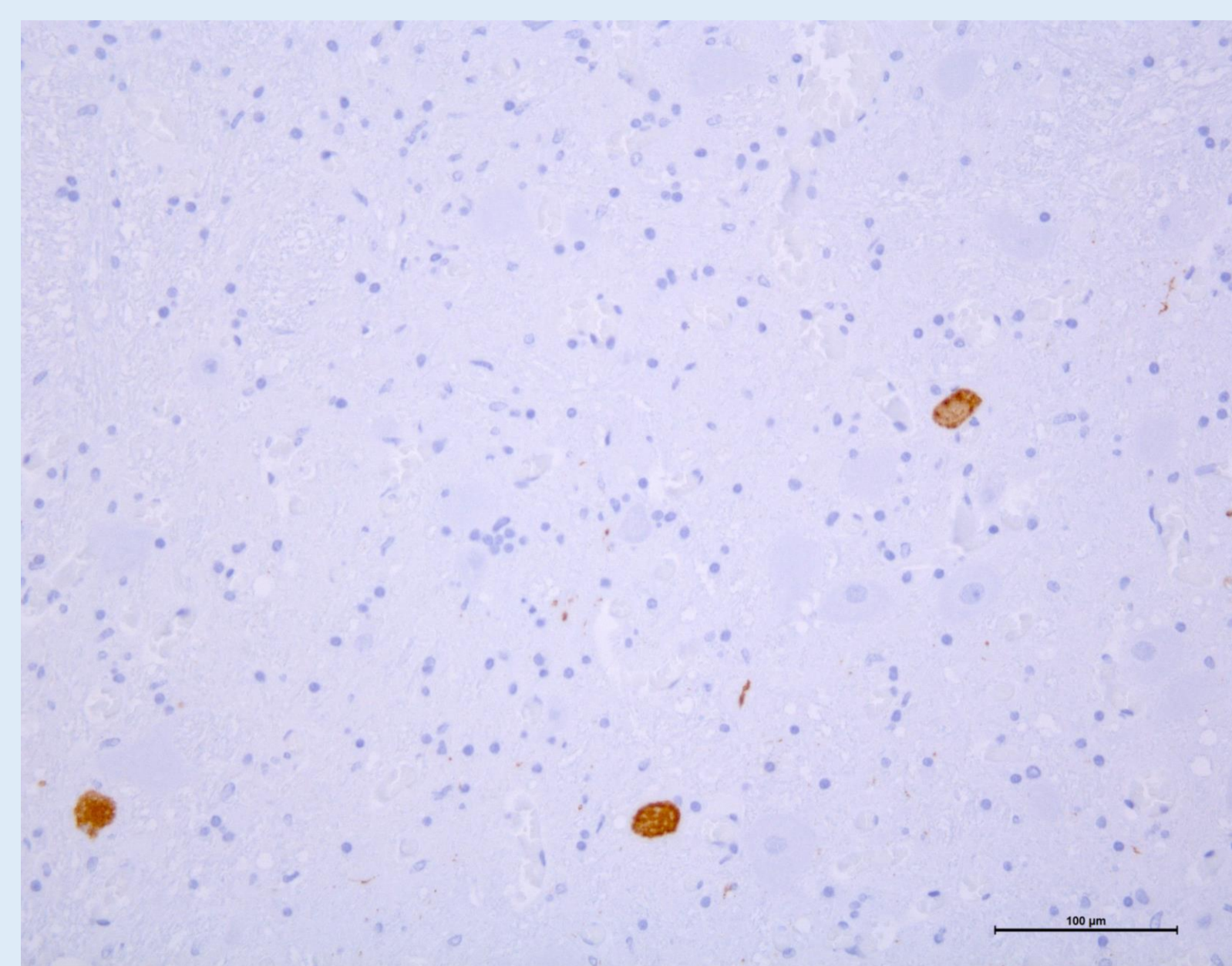

Figure 2. Positive IHC against CeMV in the brain, compatible with a chronic case (N-023/21)

Figure 3. Degenerative muscle lesions (N-128/21)



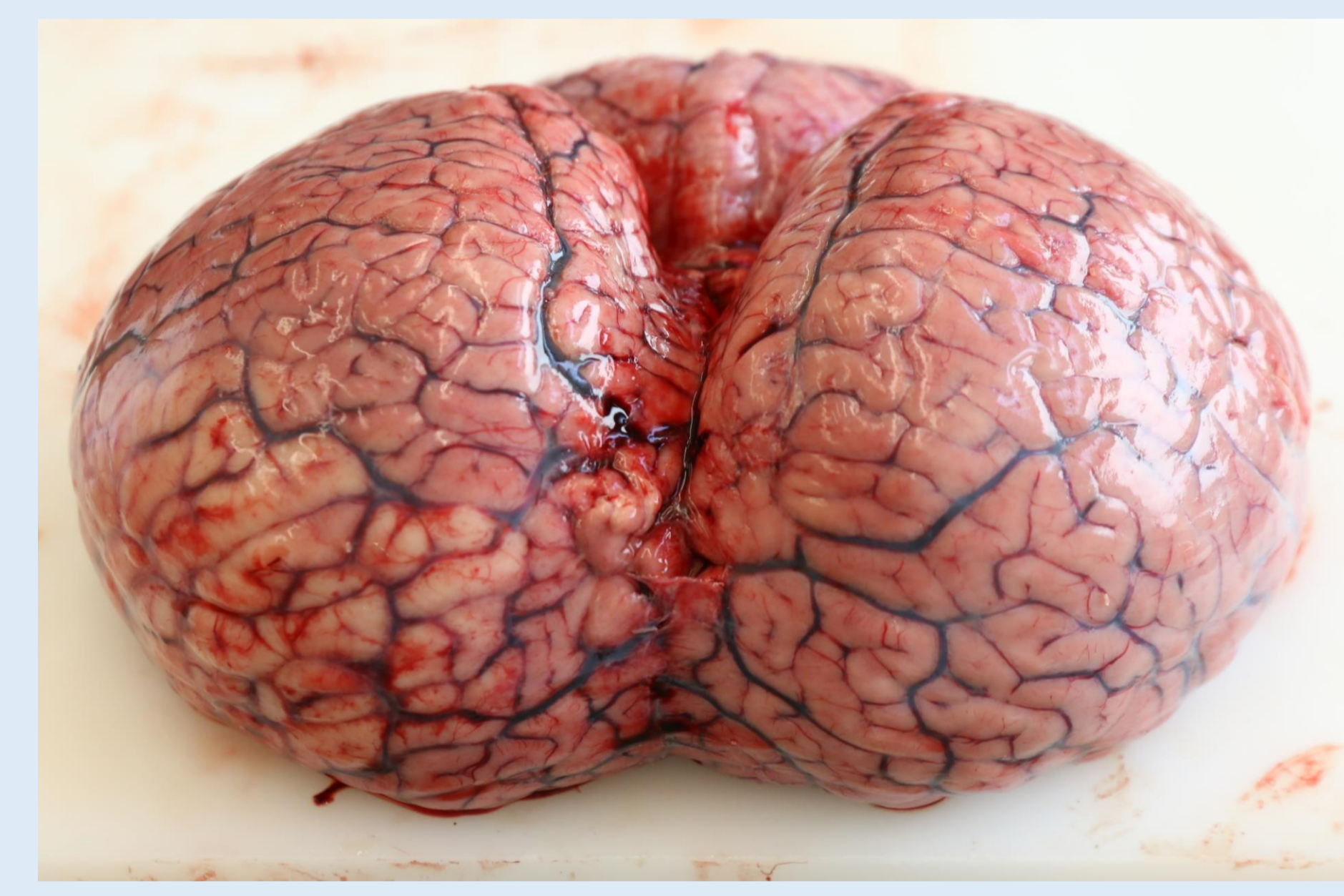

Figure 4. Focal and degenerative lesion on the right part of the brain, compatible with encephalomalacia (N-211/21)



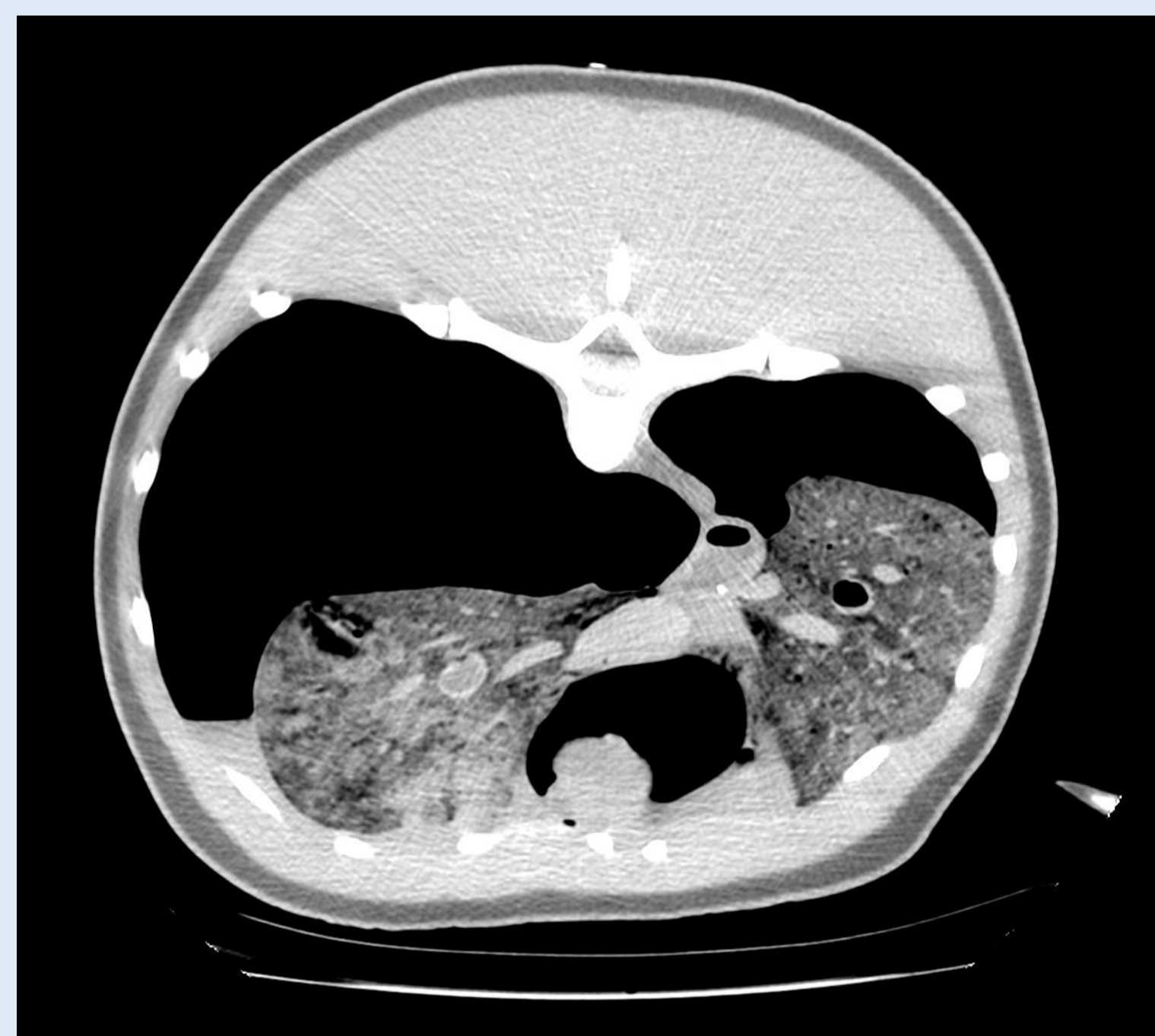

Figure 5. Tension pneumothorax due to bacterial pneumonia affecting the right lung (N-028/21)

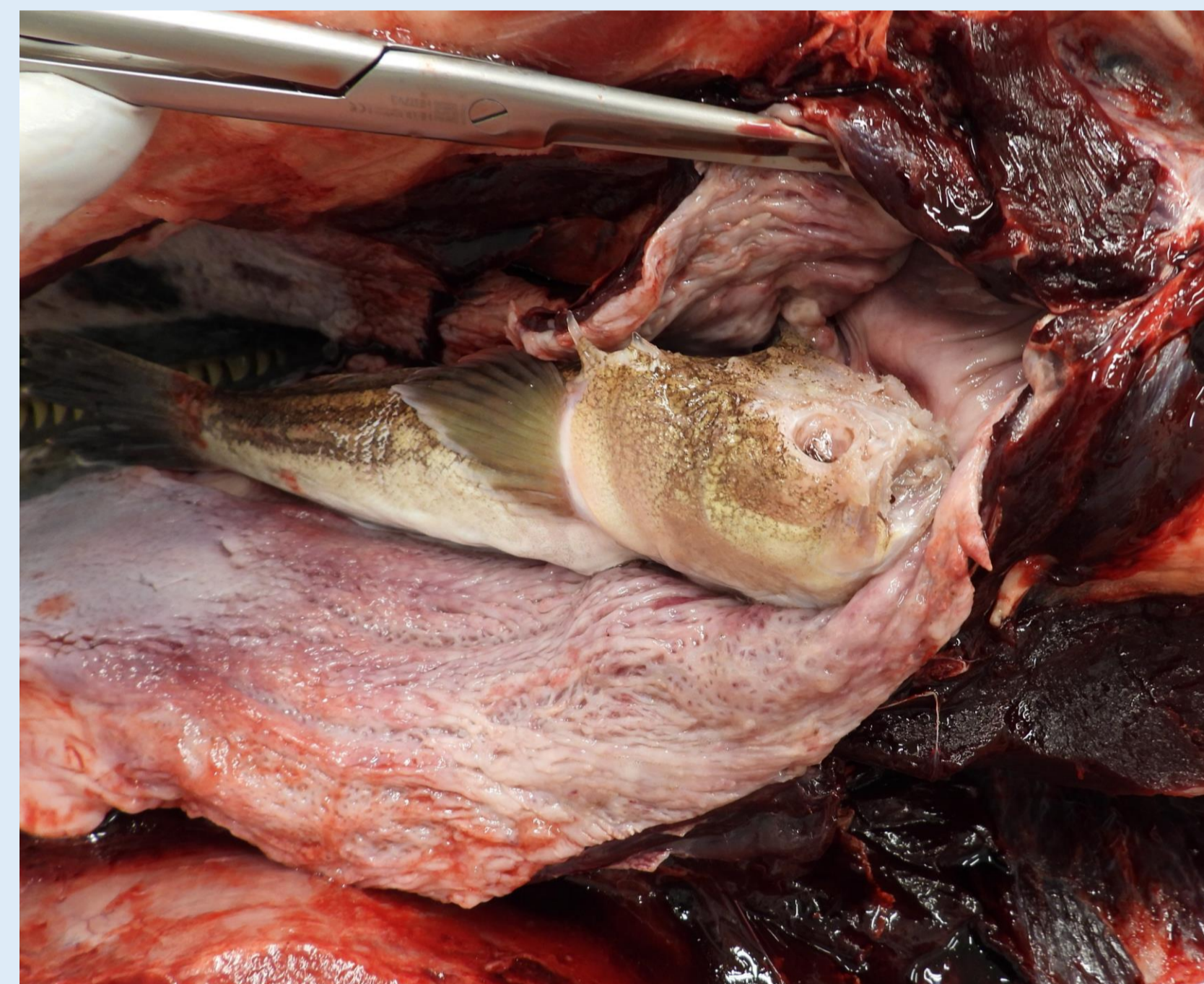

Figure 6. Rat fish (*Uranoscopus scaber*) obstructing the esophagus of the *Stenella coeruleoalba* (N-218/21)

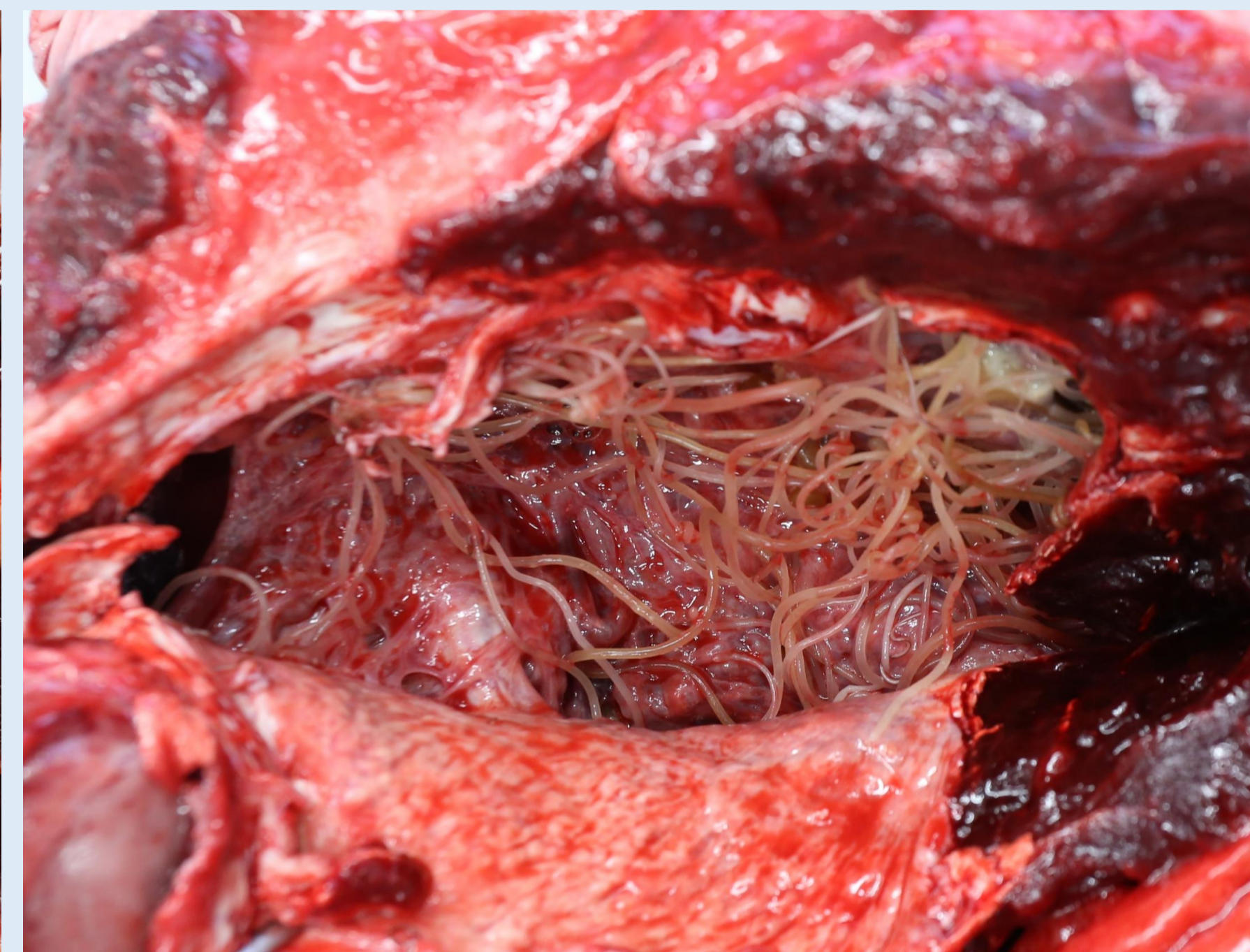

Figure 7. Presence of *Crassicauda grampicola* and *Stenurus globicephalae* (nematodes) on the pterygoid sinus (N-034/21)

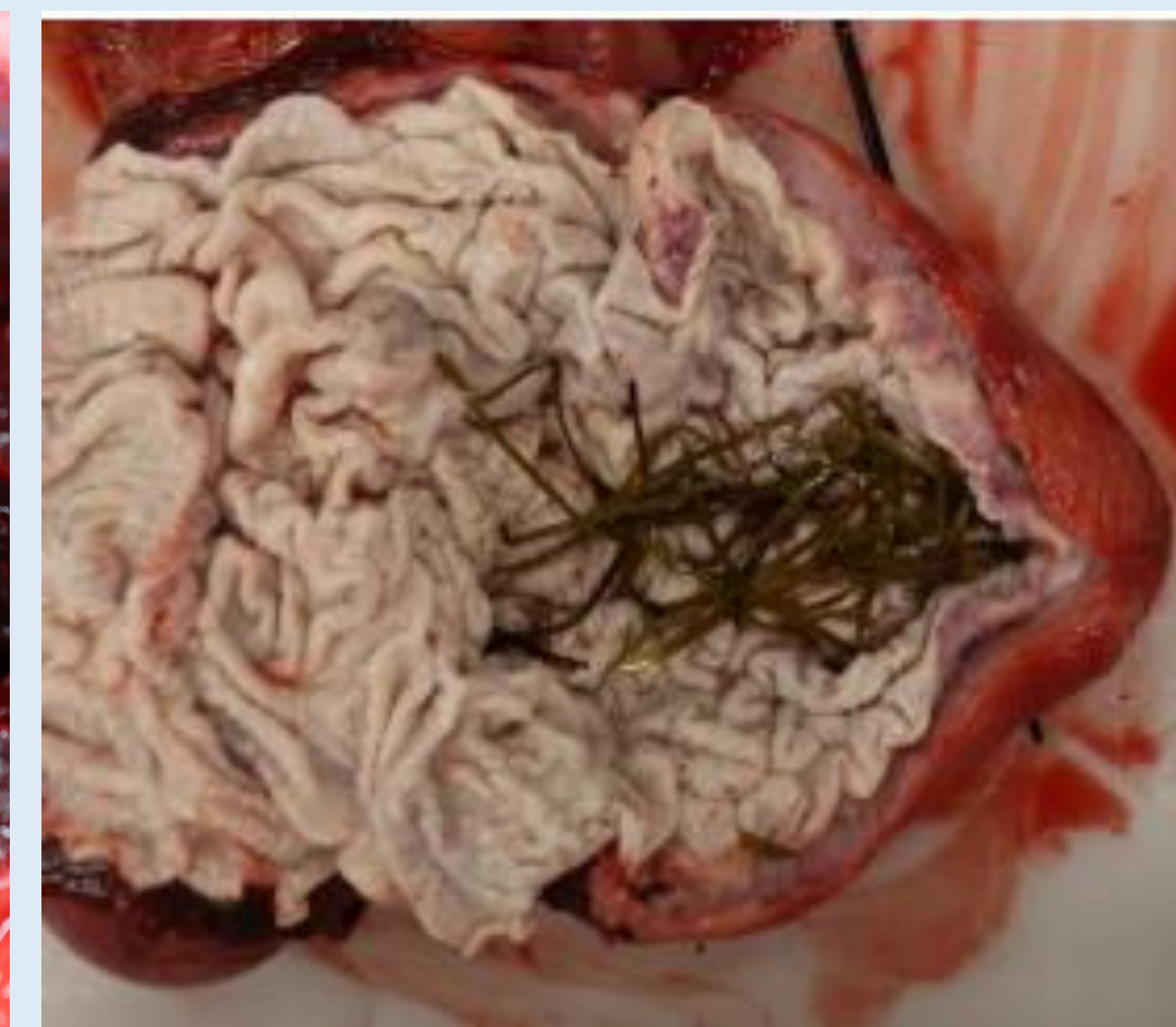

Figure 8. Presence of foreign material (algae compatible) on the keratinized stomach (N-126/21)

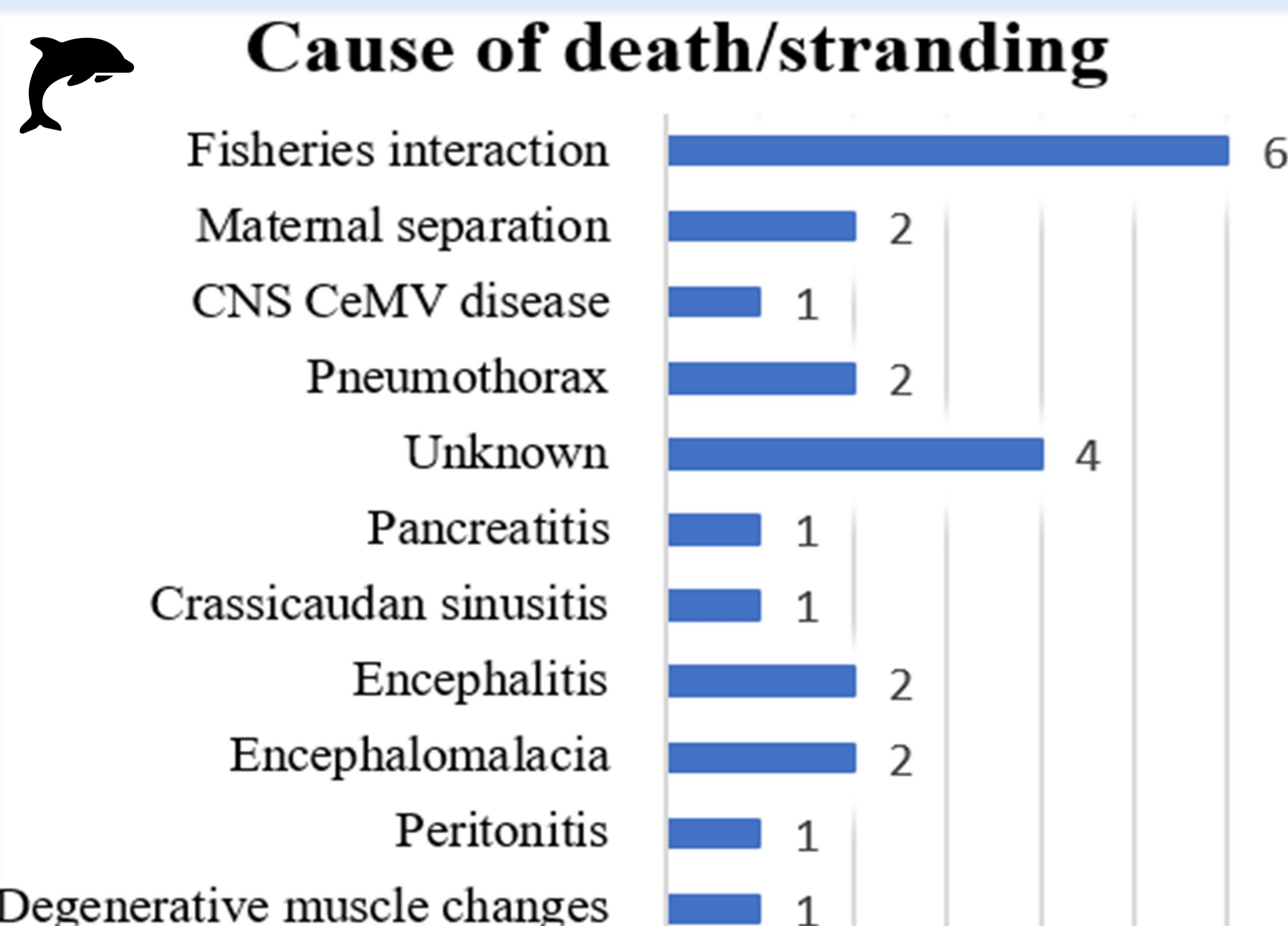

Figure 9. Causes of mortality of 23 cetaceans stranded along the Catalan coast (June 2020 – May 2021)

DISCUSSION & CONCLUSIONS

- By-catch is still the major threat to stranded cetaceans along the Catalan coast.
- There is no major evidence of CeMV outbreak.
- The presence of foreign material in the digestive tract was frequent in both animals with lesions in the CNS and those who suffered a maternal separation.
- External and internal parasites were commonly found and only had significant pathogenic effects in a few cases (e.g. *C.grampicola* in a Risso's dolphin).

Passive surveillance provides valuable information about the health status of cetaceans. However, establishing a diagnosis of death/stranding is not always possible. The diagnostic capacity is limited, and many factors influence the pathogenesis of disease and the interpretation of the results.

References:

- Bernaldo De Quirós Y, Hartwick M, Rotstein DS, Garner MM, Bogomolni A, Greer W, Niemeyer ME, Early G, Wenzel F, Moore M. 2018. Discrimination between bycatch and other causes of cetacean and pinniped stranding. *Dis Aquat Organ.* 127(2):83–95. doi:10.3354/dao03189.
- Cuvertoret-Sanz M, López-Figueroa C, O'Byrne A, Canturri A, Martí-García B, Pintado E, Pérez L, Ganges L, Cobos A, Abarca ML, et al. 2020. Causes of cetacean stranding and death on the Catalan coast (western Mediterranean Sea), 2012–2019. *Dis Aquat Organ.* 142:239–253. doi:10.3354/DAO03550
- Domingo M, Vilafranca M, Visa J, Prats N, Trudgett A, Visser I. 1995. Evidence for chronic morbillivirus infection in the Mediterranean striped dolphin (*Stenella coeruleoalba*). *Vet Microbiol.* 44(2–4):229–239. doi:10.1016/0378-1135(95)00016-4.